

EXHIBIT I

X-Ray of Tommy D. Barron Right Hand, dated February 15, 2004,
Northwest Alabama Medical Center, Winfield, Alabama.

$$\frac{8:5}{5:20}$$


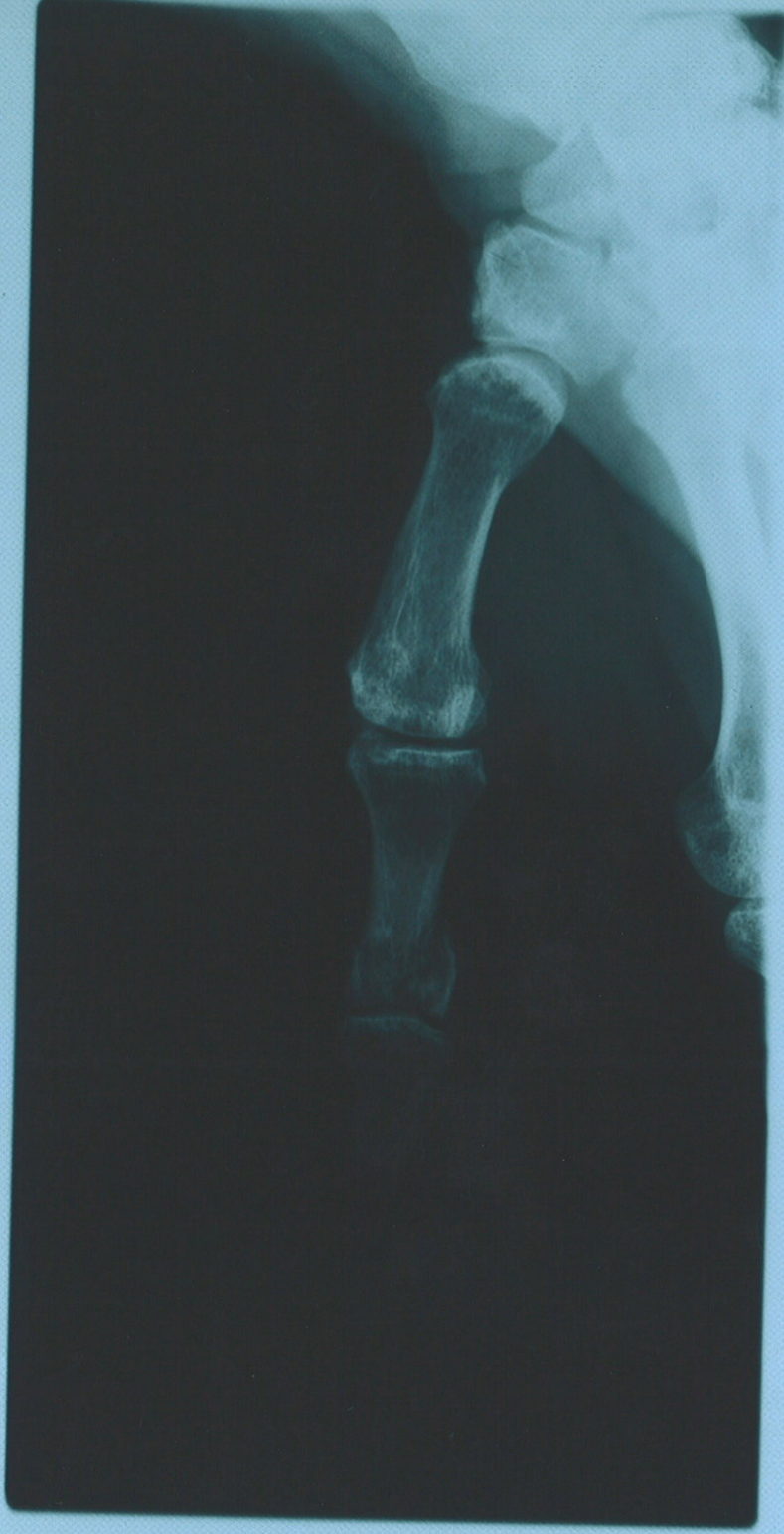

२

